SUPPLEMENTARY MATERIAL

Yes/No for A/A', mention no. of B/B' lines C/C": Mention is small and subpleural/shred/hepatization W/F: Waterfall sign with densely confluent B lines. Combination of findings in views can be marked A' В B' С C' W/F A' В B' С C' W/F A A Spine of scap Inf Angle Scapule

Yes/No for A/A', mention no. of B/B' lines

C/C': Mention is small and subpleural/shred/hepatization

W/F: Waterfall sign with densely confluent B lines. Combination of findings in views can be marked

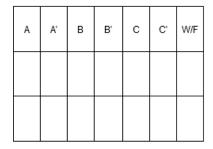

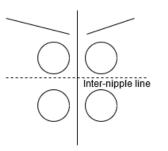

| A | A' | в | B | с | C. | W/F |
|---|----|---|---|---|----|-----|
| | | | | | | |
| | | | | | | |

Yes/No for A/A', mention no. of B/B' lines

C/C': Mention is small and subpleural/shred/hepatization W/F: Waterfall sign with densely confluent B lines. Combination of findings in views can be marked

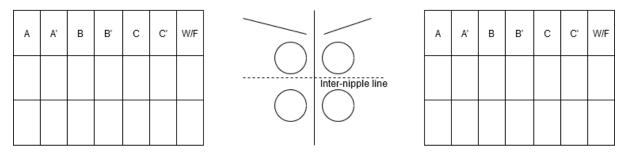

Figure 1S. Areas of lung where Ultrasound was performed.

(Top- Posterior, Middle- Axillary, Bottom- Anterior)

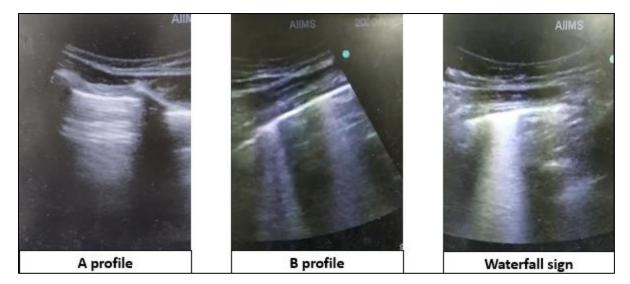

Figure 2S. Lung ultrasound profiles