

Imaging, Pulmonary Function, and Histopathologic Findings of Persistent Fibrosis in a Longitudinal Cohort Three Years after Severe COVID-19 Infection

Scarlett O. Murphy¹, Claire F. McGroder¹, Mary M. Salvatore², Belinda M. D'Souza², Kathleen M. Capaccione², Anjali Saqi³, Faisal Shaikh¹, Shannon Benesh¹, David Zhang¹, Matthew R. Baldwin¹, and Christine Kim Garcia^{1,4}

¹Division of Pulmonary, Allergy, and Critical Care Medicine, ²Department of Radiology, ³Department of Pathology and Cell Biology, ⁴Columbia Precision Medicine Institute, Columbia University Irving Medical Center; New York, NY, 10032.

Corresponding author: Christine Kim Garcia, MD, PhD, Professor of Medicine, Columbia University Irving Medical Center; 650 W. 168th St., Black Building Room BB9-903D, New York, NY; 10032, Tel: 212-304-7659; email: ckg2116@cumc.columbia.edu.

Funding Statement: This work was supported by the NIH (T32HL105323 to SOM; UL1TR001873 to MRB; R01HL093096 to CKG) and the Department of Defense (PR202907 to CKG and MRB).

Contributor Statement: MRB and CKG conceptualized the study. SOM, CFM, FS, SB, DZ, and CKG recruited patients and collected clinical data and samples. MMS, BMD and KMC analyzed imaging studies. AS analyzed histopathologic lung slides, SM and CFM performed statistical analysis. SOM and CKG wrote the first draft of the manuscript, and all authors reviewed and edited the text.

Competing Interests: CMcG reports relationship with Boehringer Ingelheim outside the scope of this study. MS reports relationships with Boehringer Ingelheim, Genentech, Bioclinica, AbbVie, Lunglife AI, the France Foundation, and Peer View outside the scope of this study. KMC reports relationships with Cardinal Health and Guidepoint outside the scope of this study. AS reports relationships with Boehringer Ingelheim, Genentech, Gilead, AbbVie, and Veracyte outside the scope of this study. CKG reports a relationship with Rejuvenation Technologies, Inc. and Boehringer Ingelheim outside the scope of this study.

ABSTRACT: Fibrotic-like abnormalities are present in 60% of a single-center, longitudinal, multi-ethnic cohort 3-years after severe COVID-19. They are independently associated with male sex, low BMI, shorter telomere length, increased severity of illness, and mechanical ventilation; Black race and asthma are protective. Participants with fibrotic-like abnormalities are more likely to have reduced diffusion capacity and 6-minute walk distance. Fibrotic-like abnormalities persist but modestly improve over time. Transbronchial biopsies show small airways histopathology, consistent with high prevalence of air trapping in expiration, and infrequent interstitial thickening. This study highlights the need for continued monitoring of patients with persistent fibrosis after severe COVID-19.

INTRODUCTION:

Survivors of COVID-19 can have persistent respiratory symptoms and radiographic abnormalities years after initial infection. Large cohort studies from the UK¹ and China² have reported that 11 to 36% have residual lung abnormalities following COVID-19. Radiographic imaging typically shows attenuation of inflammatory findings, including ground glass and consolidation, during the first year. However, fibrotic-like abnormalities of reticulation and traction bronchiectasis often persist, especially in patients who initially had severe or critical illness^{2,3}. These residual fibrotic changes are associated with restriction and reduced diffusion capacity^{2,3}. To our knowledge, there are no studies detailing histopathological correlates of persistent fibrotic changes 3-years post-COVID-19. We report longitudinal outcomes of a multi-ethnic cohort of severe COVID-19 survivors from New York City at 3-years, including radiologic, physiologic, functional, symptomatic assessments of 102 participants, and histopathological analysis of transbronchial lung biopsies for five participants with persistent fibrosis.

METHODS:

We enrolled community dwelling adults ≥ 21 years who were hospitalized for severe or critical COVID-19 between March 1st and May 15th, 2020, with sampling weighted to include ~50% requiring invasive mechanical ventilation. Patients who had participated in our prior studies at 4-months⁴ and 15-months⁵ were first approached for enrollment at 3-years. We recruited additional patients with the same inclusion criteria and sample weighting to maintain a sample size ~100 (**Figure S1**, supplement methods). All participants completed high-resolution thoracic computed tomography (HRCT), pulmonary function testing, and symptom questionnaires. Five participants with fibrosis consented to bronchoscopy and transbronchial biopsy for histopathologic analysis.

We tested associations between clinical characteristics, genomic biomarkers and radiographic patterns using Mann-Whitney, Wilcoxon signed Rank, McNemar's and Fischer

exact tests. We calculated Spearman's rank correlation coefficients between HRCT scores and 3-year clinical measurements. We included statistically significant univariate associations that were biologically plausible in adjusted analyses. To avoid confounding and to minimize overparameterization, we generated covariate balanced propensity scores (CBPS) that included possible confounding variables. We used generalized additive logistic models (GAMs) to assess for potential non-linear associations between risk factors and fibrosis. We estimated odds ratios via logistic regression if there was no evidence of non-linearity. For risk factors with non-linear associations, we estimated tertile-specific odds ratios.

RESULTS:

Three years after acute COVID-19 hospitalization, we enrolled 102 participants with a mean(SD) age of 60(12) years; 55(54%) were male, 62(61%) were non-White, and 50(49%) required mechanical ventilation (**Table S1**). Over 70% previously participated in our 4-month and/or 15-month post-COVID studies (**Figure S1**).⁵ While there was no difference in demographics or clinical variables between those who did or did not follow up after the 15-month study, the 27 participants who were newly recruited to participate in the 3-year study were slightly older and reported decreased physical activity (**Table S2** and **Table S3**). More than 67% had radiographic abnormalities, including 61% with fibrotic-like abnormalities, characterized by reticulations and traction bronchiectasis (**Figure 1**, **Tables S4** and **S5**).

In unadjusted analyses, participants with fibrotic-like abnormalities were more often male, had lower BMI, shorter telomere length, higher admission sequential organ failure assessment (SOFA) scores, longer hospitalization, and more frequently required mechanical ventilation. Black race and patient-reported asthma were negatively associated with fibrosis (**Table S1**). In adjusted analyses, male sex, lower BMI, shorter telomere length, SOFA score, and days of mechanical ventilation were independently associated with increased odds of

fibrotic-like abnormalities (**Table 1**), consistent with our 4-months⁴ and 15-month⁵ studies. Black race and self-reported asthma remained protective, a novel finding.

Fibrotic-like abnormalities were associated with lower diffusion capacity (DLCO), lower 6-minute walk distance (6MWD), lower physical activity, slower gait-speed, and higher prevalence of pre-frailty (**Table 2**). The 6MWD, but not the other markers of frailty, were associated with fibrotic-like abnormalities after adjusting for severity of illness. Reticulation and traction bronchiectasis scores were weakly correlated with DLCO and dyspnea (**Table S6**).

Among participants with thoracic CT abnormalities who also participated at 4-months or 15-months, fibrotic-like abnormalities improved over time, with decreasing reticulation scores (**Table S7**). For 56 participants with imaging at 4-months and 3-years, 29% showed improvement and the rest had stable findings (**Table S8**). For 77 participants with imaging at 15-months and 3-years, 9% showed improvement and the rest had stable findings. None had worsening fibrosis. Among those who were evaluated at 15-months and 3-years, there was more air trapping at 3-years (88.7% vs. 48.6%, $p < 0.001$, **Table S9**). Air trapping was partially explained by asthma but was not associated with fibrotic-like abnormalities (**Table S10**). Participants had higher cough scores at 3-years than at 15-months, but cough was not associated with air trapping or fibrosis (**Tables S10 and S11**).

Five participants with fibrosis scores in the top quartile (**Table S12, Figure S2**) agreed to undergo bronchoscopy with transbronchial lung biopsy (**Figure 1**). Evidence of small airways disease, primarily peribronchiolar metaplasia, was found in four of four biopsies containing small airways. All five biopsies contained alveoli but only one showed increased interstitial thickness and fibrosis.

DISCUSSION:

In this single-center, New York City-based, Black and Hispanic-predominant cohort of adult COVID-19 survivors 3-years from the initial wave, we find a 60% prevalence of fibrotic-like

abnormalities, which is associated with reduced DLCO and 6MWD. We report the novel findings that Black race and asthma are protective of post-COVID fibrosis. Histopathological analyses show predominantly small airways disease, which is consistent with the high prevalence of air trapping on expiratory imaging, and rare interstitial thickening.

Similar to prior studies, we find that greater severity of initial illness^{1-3 6}, duration of hospitalization or ventilatory support³, and shorter telomere lengths⁷ are independent risk factors of post-COVID fibrosis. We identify male sex as a risk factor for post-COVID fibrosis, consistent with its risk for Idiopathic Pulmonary Fibrosis (IPF). Those with lower BMI are more likely to survive COVID-19 acute respiratory distress syndrome (ARDS)⁸, and may be at increased risk of post-COVID fibrosis. People with mild or well-controlled asthma do not have an increased risk of death or COVID-19 hospitalization⁹, and here we find asthma is associated with less post-COVID fibrosis. Consistent with a report of increased air trapping within the first 6 months following COVID-19¹⁰, we find a high prevalence of small airways disease (89%) that is apparent in biopsy specimens.

The 60% prevalence of fibrotic-like imaging abnormalities at 3-years likely reflects the high numbers of patients who underwent mechanical ventilation. In comparison, the Wuhan, China cohort had a prevalence of fibrotic abnormalities of 47% among those requiring high-flow nasal oxygen or mechanical ventilation.² While we observed normalization of pulmonary function and 6MWD at 15-months,⁵ we now find reduced DLCO and 6MWD are associated with fibrotic-like abnormalities.

Limitations of our study include the 30% attrition from the 15-month study and lower physical activity of newly recruited participants, despite having similar demographics and initial severity of acute COVID-19 illness.

In summary, we observe a high prevalence of persistent fibrotic-like abnormalities that are associated with pulmonary degradations among survivors of severe COVID-19 at 3-years. Thus, there is an ongoing urgency for continued monitoring of survivors of severe COVID-19.

Acknowledgements

The authors gratefully acknowledge the contributions of the COVID-19 survivors, clinical research coordinators William Quigley and Hector Himede, and technical expertise of Mason Amelotte and Lesley Vickers.

Table 1. Adjusted Associations between Clinical Variables and Fibrotic-like Radiographic Abnormalities at 3 Years Post-COVID

Variable	Odds Ratio	95% CI	P-Value
Age at hospital admission			0.18
Tertile 1: 22-50 (ref)	1.00		
Tertile 2: 51-61	0.95	(0.35, 2.6)	
Tertile 3: 62-78	2.19	(0.77, 6.19)	
Male Sex	3.52	(1.4, 8.85)	0.007
Age-Adjusted Telomere Length Percentile†	0.82	(0.66, 1)	0.025
BMI on Admission	0.94	(0.88, 1)	0.044
Ventilator Days	1.08	(1.04, 1.12)	<0.001
SOFA Score on Admission			<0.001*
Tertile 1: 0-2 (ref)	1.00		
Tertile 2: 3-4	1.47	(1.54, 12.34)	
Tertile 3: 5-11	2.54	(3.75, 43.29)	
Black or African American Race‡	0.37	(0.14, 0.98)	0.045
Current or Former Smoker	0.64	(0.26, 1.59)	0.34
History of Asthma	0.30	(0.09, 0.95)	0.041

Given that the study sample size would not support a single multivariable model, individual models were created for each independent variable listed in the table. Covariate balanced propensity scores specific to each independent variable were generating from the other potentially confounding covariables, including (age, sex, race, BMI, admission SOFA score, telomere length percentile, ventilator days, history of asthma, and smoking history). Abbreviations: OR, odds ratio; CI, confidence interval; BMI, body mass index; SOFA, sequential organ failure assessment.

*P-for-trend between tertiles

†per 10% increase in telomere length

‡as compared to White, Asian, or Other Race

Table 2. Associations of pulmonary function, physical function, and symptoms, with fibrotic-like abnormalities at 3 years post-COVID-19.

	Total, (N=102)	Fibrotic-Like Abnormalities* (N=62)	Normal or Non- fibrotic Abnormality (N=40)	P-value†	Adjusted P-value‡
FVC %Predicted, mean(SD)‡	87.5 (17.1)	86.6 (18.2)	87.5 (17.1)	0.80	
Reduced FVC, N(%)‡	27 (26.7%)	16 (25.8%)	11 (27.5%)	0.79	
DLCO %Predicted, mean(SD)‡	81.2 (20.2)	77.7 (20.2)	86.8 (19.2)	0.028	
Reduced DLCO, N(%)‡§	41 (40.6%)	32 (51.6%)	9 (22.5%)	0.004	
6MWD %Predicted, mean(SD)¶	72.8 (18.4)	69.8 (17.7%)	77.3 (18.7)	0.049	0.018
Reduced 6MWD, N(%)¶#	60 (61.9%)	42 (72.4%)	18 (46.2%)	0.009	
Weak Grip, N(%)♣	41 (40.2%)	26 (41.9%)	15 (37.5%)	0.66	
Decreased Activity, N(%)♣	10 (9.8%)	9 (14.5%)	1 (2.5%)	0.046	0.24
Exhaustion, N(%)♣	32 (31.4%)	22 (35.5%)	10 (25.6%)	0.26	
Slow 4.57 M Walk Speed, N(%)♣	29 (28.4%)	23 (37.1%)	6 (15.0%)	0.016	0.46
Weight Loss > 10 lbs, N(%)♣	19 (18.6%)	11 (17.7%)	8 (20.0%)	0.78	
Prefrail, N(%)♥	60 (58.8%)	42 (67.7%)	18 (45.0%)	0.023	0.51
Frail, N(%)♥	12 (11.8%)	8 (12.9%)	4 (10.0%)	0.76	
Frail or Prefrail, N(%)	72 (70.6%)	50 (80.6%)	22 (55.0%)	0.006	0.65
UCSD SOBQ Score, median (IQR)	30 (9-55)	36.5 (13-58)	25.5 (5.5-48)	0.12	
MMRC Dyspnea Score, mean (SD)	1.2 (1.1)	1.2 (1.1)	1.2 (1.2)	0.94	
Cough Severity ≥30, N(%)	38 (37.2%)	24 (38.7%)	14 (35.0%)	0.71	

Abbreviations: FVC, forced vital capacity; FEV1, forced expiratory volume in 1 second; DLCO, diffusion capacity for carbon monoxide; 6MWD, six-minute walk distance; VAS, visual analogue scale from 0 - 100.

*Fibrotic-like abnormalities include reticulations, traction bronchiectasis, or honeycombing

†Exact McNemar's test for comparison of binary outcomes and Wilcoxon signed rank test for comparison of continuous outcomes. The adjusted p-value was generated using a covariate balanced propensity model including the indicated variable, age, sex, SOFA score at admission, maximum level of oxygen support during hospitalization, and the hospital length of stay.

‡Data missing for one individual (N=101 for full group, N=39 for those with non-fibrotic abnormalities)

§Per 2017 ATS/ERS guidelines

¶Data missing for 4 individuals (N=97 for full group, N=58 for those with fibrotic changes, N=39 for those with non-fibrotic changes)

#<80% predicted based on sex, age, height, and weight, per 2017 ATS/ERS guidelines

♣Included as a Fried Frailty Phenotype measure. Weight loss >10 lb based on follow-up visit weight.

♥Pre-frail: 1-2 positive Fried Frailty phenotype domains, Frail 3-5 positive Fried Frailty phenotype domains.

REFERENCES:

1. Stewart I, Jacob J, George PM, et al. Residual Lung Abnormalities after COVID-19 Hospitalization: Interim Analysis of the UKILD Post-COVID-19 Study. *Am J Respir Crit Care Med* 2023;207(6):693-703. doi: 10.1164/rccm.202203-0564OC
2. Han X, Chen L, Guo L, et al. Long-term radiological and pulmonary function abnormalities at 3 years after COVID-19 hospitalisation: a longitudinal cohort study. *Eur Respir J* 2024;64(1) doi: 10.1183/13993003.01612-2023 [published Online First: 20240718]
3. Ribeiro Carvalho CR, Lamas CA, Visani de Luna LA, et al. Post-COVID-19 respiratory sequelae two years after hospitalization: an ambidirectional study. *Lancet Reg Health Am* 2024;33:100733. doi: 10.1016/j.lana.2024.100733 [published Online First: 20240417]
4. McGroder CF, Zhang D, Choudhury MA, et al. Pulmonary fibrosis 4 months after COVID-19 is associated with severity of illness and blood leucocyte telomere length. *Thorax* 2021 doi: 10.1136/thoraxjnl-2021-217031 [published Online First: 2021/05/01]
5. McGroder CF, Salvatore MM, D'Souza BM, et al. Improved pulmonary function and exercise tolerance despite persistent pulmonary fibrosis over 1 year after severe COVID-19 infection. *Thorax* 2024;79(5):472-75. doi: 10.1136/thorax-2023-220370 [published Online First: 20240415]
6. Babar M, Jamil H, Mehta N, et al. Short- and Long-Term Chest-CT Findings after Recovery from COVID-19: A Systematic Review and Meta-Analysis. *Diagnostics (Basel)* 2024;14(6) doi: 10.3390/diagnostics14060621 [published Online First: 20240314]
7. Wang Q, Codd V, Raisi-Estabragh Z, et al. Shorter leukocyte telomere length is associated with adverse COVID-19 outcomes: A cohort study in UK Biobank. *EBioMedicine* 2021;70:103485. doi: 10.1016/j.ebiom.2021.103485 [published Online First: 20210723]
8. Anderson MR, Geleris J, Anderson DR, et al. Body Mass Index and Risk for Intubation or Death in SARS-CoV-2 Infection : A Retrospective Cohort Study. *Ann Intern Med* 2020;173(10):782-90. doi: 10.7326/M20-3214 [published Online First: 2020/07/30]
9. Dolby T, Nafilyan V, Morgan A, et al. Relationship between asthma and severe COVID-19: a national cohort study. *Thorax* 2023;78(2):120-27. doi: 10.1136/thoraxjnl-2021-218629 [published Online First: 20220330]
10. Cho JL, Villacreses R, Nagpal P, et al. Quantitative Chest CT Assessment of Small Airways Disease in Post-Acute SARS-CoV-2 Infection. *Radiology* 2022;304(1):185-92. doi: 10.1148/radiol.212170 [published Online First: 20220315]

Figure Legends

Figure 1 A. High resolution Computed Tomography (HRCT) chest scores for 102 post-COVID-19 survivors at 3 years. The patterns are segregated into non-fibrotic and fibrotic patterns. **B.** Change in individual CT pattern scores for 75 individuals 3-years after COVID-19 who at least one prior scan. This includes 41 participants with scans at all time points (4-month, 15-month, 3-year), 72 individuals with scans for only the last two time points, and 3 individuals with scans for only the first and last time points. Each line represents an individual. **C.** Representative example of one study participant with persistent radiographic abnormalities. HRCT reticulation scores at 4-month, 1-, and 3-year were 8.4, 7.8, and 6.8, respectively. Traction bronchiectasis scores at 4-month, 1-, and 3-year were 5, 3, and 4, respectively. **D.** Lung transbronchial biopsies of two participants whose fibrosis scores were in the top quartile. The top row shows the lung histopathology of the same participant whose HRCT scan is shown in **C**. The lung shows evidence of small airways disease with peribronchiolar metaplasia; H&E (left) and Masson trichome (right) stained slides are shown. The bottom row shows the lung histopathology of another participant (HRCT scans shown in **Figure S2** panel E) with alveolar interstitial thickening by fibromyxoid tissue and type 2 cell hyperplasia; H&E (left) and Movat (right) stained slides are shown. Bars represent 100 microns.

A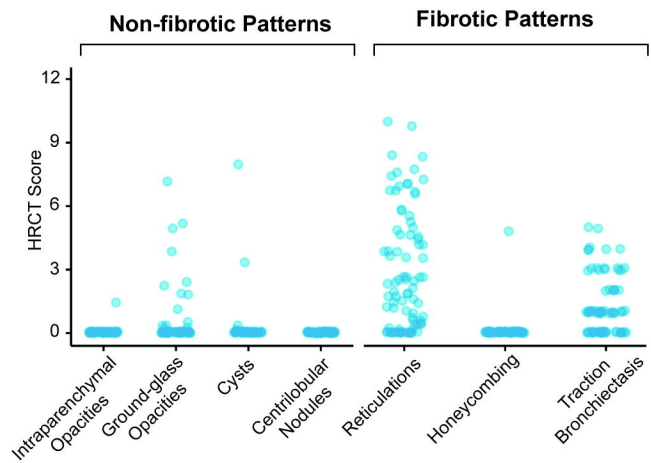 **B**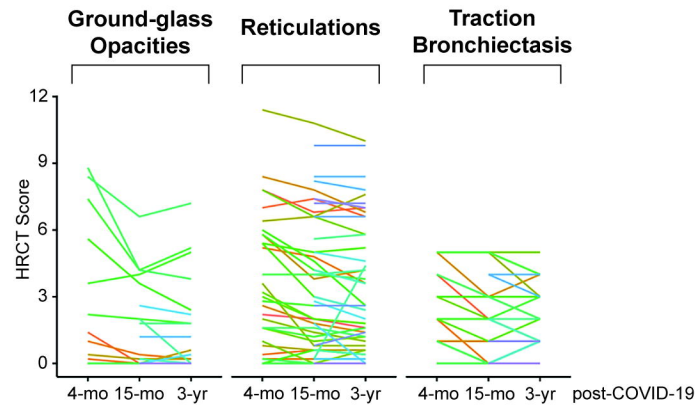 **C**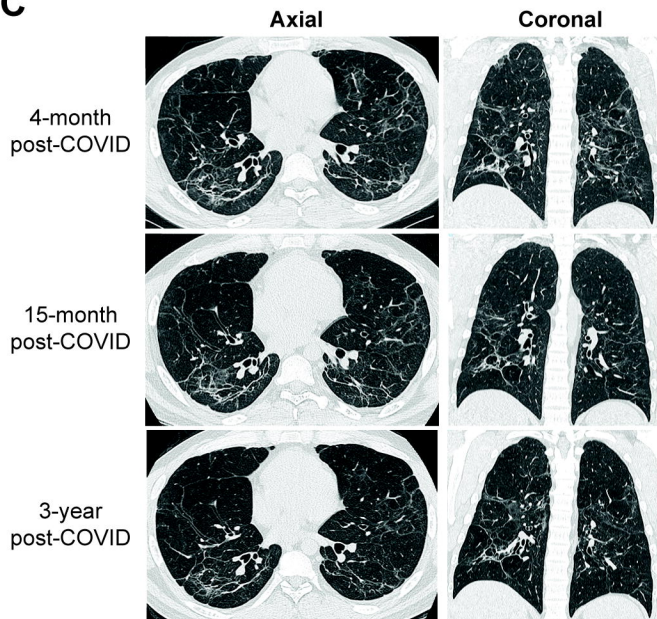 **D**