

## **Injury of the Corticofugal Tract from the Secondary Motor Area in Middle Cerebral Territory Infarction: A DTI Study**

**Jeong Pyo Seo<sup>1</sup>, Seong Ho Yun<sup>2\*</sup>**

<sup>1</sup>Department of Physical Therapy, College of Health and Welfare Sciences, Dankook University, Cheonan, Republic of Korea. PhD, PT

<sup>2</sup>Department of Public Health Sciences, Graduate School, Dankook University, Cheonan, Republic of Korea. MS, PT

**Short title:** Injury of CFT in MCA infarction

**\* Correspondence:**

Seong Ho Yun

yshpt2107@naver.com

119, Dandae-ro, Dongnam-gu, Cheonan-si, Chungcheongnam-do, Republic of Korea

**The total word count of the manuscript:** 3475

## **Abstract**

**Background and Purpose:** Middle cerebral artery (MCA) territory infarction commonly induces a variety of motor function deficits because it involves multiple descending motor pathways, including the corticospinal tract (CST) and corticofugal tract (CFT). Despite the importance of the MCA territory for motor function, there is currently insufficient evidence regarding an injury of the CFT from the secondary motor area in MCA territory infarctions. We investigated injury of the CFT from the secondary motor area and CST in patients with MCA using diffusion tensor tractography (DTT).

**Methods:** Thirty-five patients with MCA territory infarctions and 30 controls were recruited. DTT parameters, including fractional anisotropy (FA) and tract volume (TV), of the CST and CFTs from the dorsal premotor cortex (dPMC) and supplementary motor area (SMA), were analyzed.

**Results:** In the affected hemisphere, the FA values of the CFTs from the secondary motor areas and CST were significantly lower than those in the unaffected hemisphere and control groups. Additionally, the TV of the CFTs from the dPMC and SMA were significantly lower than those from the unaffected hemisphere.

**Conclusion:** We observed concurrent injury to the CFTs from the secondary motor area and CST after MCA territory infarction. Our findings explain the neural mechanisms underlying motor weakness and limb kinetic apraxia in patients with MCA.

**Key Words:** Corticofugal tract, Corticospinal tract, Diffusion tensor imaging, Middle cerebral artery

**Abbreviations:** CST, Corticospinal tract; CFT, Corticofugal tract; DSI, Diffusion spectrum magnetic resonance imaging; DTI, Diffusion tensor imaging; DTT, Diffusion tensor tractography; FA, Fractional anisotropy; MCA, Middle cerebral artery; dPMC, Dorsal premotor cortex; ROI, Region of interest; SMA, Supplementary motor area; TV, Tract volume

## 1. Introduction

The middle cerebral artery (MCA) territory is most frequently affected in ischemic stroke.<sup>1</sup> It supplies blood to various brain regions, including the frontal lobe, the lateral surface of the parietal and temporal lobes, and integrative associative areas.<sup>2-4</sup> As the MCA supplies blood to large brain regions, MCA territory infarcts induce a variety of neurological and motor deficits in hand function, posture control, and balance.<sup>5-9</sup>

In the human brain, motor function is associated with various neural tracts, including the corticofugal tract (CFT), corticospinal tract (CST), corticoreticulospinal tract, and corticorubrospinal tract.<sup>10-15</sup> The primary function of CFTs from the secondary motor area, which is classified as the premotor cortex (PMC) and supplementary motor area (SMA), is motor planning.<sup>16</sup> Consequently, injury of the CFTs from the secondary motor area commonly induces limb kinetic apraxia, which is the inability to make precise or exact movements with the hands and upper or lower extremities.<sup>17</sup> Additionally, motor weakness could be associated with CST injury and limb kinetic apraxia, which results from the injury of the CFTs from the secondary motor area.<sup>11</sup> Therefore, accurate evaluation of CFTs from the secondary motor area and CST states is essential for successful stroke rehabilitation, including prediction of prognosis and establishment of therapeutic strategies.<sup>18-20</sup>

Diffusion tensor tractography (DTT), derived from diffusion tensor imaging (DTI), provides a unique advantage for three-dimensional visualization of CST integrity and estimation.<sup>21,22</sup> It also allows for three-dimensional reconstruction of the CFTs from the secondary motor area.<sup>10,11,18,23</sup> Some previous studies demonstrated the injury of CFTs from the secondary motor area in patients with traumatic brain injury, corona radiata infarct, and Parkinson's disease.<sup>18,23,24</sup> However, there is currently a lack of evidence regarding limb kinetic apraxia caused by injury of the CFTs from the secondary motor area in patients with MCA territory infarction. Therefore, in this study, we attempted to investigate CFT injury

from the secondary motor area and CST in patients with MCA territory infarction using DTT.

## Methods

### Subjects

Thirty-five patients with MCA territory infarct (23 males, 12 females; mean age, 58.2 years; range 34–69) and 30 age- and sex-matched control subjects (20 males, 10 females; mean age, 60.7 years; range 41–80) with no history of neurological or psychiatric disease were recruited in the present study. Patients with MCA territory infarcts were recruited according to the following inclusion criteria: (1) first-ever stroke, (2) age 30–70 years, (3) duration from onset to the time of MRI scanning < 8 weeks, and (4) MCA territory infarct (involving superficial anterior, superficial posterior, and deep territories),<sup>25,26</sup> as confirmed by a neuroradiologist. Patients who showed severe cognitive problems (Mini-Mental State Examination score < 25) and severe motor weakness (Medical Research Council grade  $\leq$  2) were excluded. All participants provided written informed consent in accordance with the Declaration of Helsinki. The study protocol was approved by the Institutional Review Board of the Yeungnam University Hospital (YUMC-2021-03-014).

### Diffusion tensor imaging and tractography

DTI data were acquired within 8 weeks of onset using a 1.5 T Philips Gyro Scan Intera (Hoffman-La Roche, Best, The Netherlands) with single-shot echo-planar imaging. For each of the 32 non-collinear diffusion-sensitizing gradients, 65 contiguous slices were acquired parallel to the anterior or posterior commissure line.<sup>27</sup> The imaging parameters were as follows: acquisition matrix  $= 96 \times 96$ , reconstructed to matrix  $= 192 \times 192$ , field of view  $= 240 \times 240$  mm, TR  $= 10,398$  ms, TE  $= 72$  ms, parallel imaging reduction factor (SENSE factor)  $= 2$ , EPI factor  $= 59$ ,  $b = 1000$  s/mm<sup>2</sup>, NEX  $= 1$ , slice gap  $= 0$ , and slice thickness  $= 2.5$  mm.<sup>27</sup>

The Oxford Centre for Functional Magnetic Resonance Imaging of the Brain Software Library (FSL; [www.fmrib.ox.ac.uk/fsl](http://www.fmrib.ox.ac.uk/fsl)) (FSL version 5.0, FMRIB, Oxford, UK) was used to analyze the diffusion-weighted imaging data. Affine multiscale two-dimensional registration was applied to correct the head motion effect and image distortion due to eddy currents. Fiber tracking using probabilistic tractography in the default tractography method based on a multifiber model was applied with tractography routines implemented in FMRIB (5000 streamline samples, 0.5 mm step lengths, curvature thresholds = 0.2).

CFTs from the dorsal premotor cortex (dPMC), SMA, and CST were determined by selecting the fibers passing through the seed region and target regions of interest (ROI). To reconstruct the CFTs from the dPMC and SMA, the seed ROIs were placed on the crus cerebri on the fractional anisotropy (FA) map, and the target ROIs were placed on the dPMC and SMA, as reported in previous studies.<sup>28,29</sup> For analysis of the CSTs from the precentral knob, the seed ROI was placed on the CST portion of the lower pons on the color map, and the target ROI was placed on the M1 at the axial slice.<sup>30,31</sup> The results were visualized at the threshold of two streamlines through each voxel to analyze 5000 samples generated from each seed voxel. The FA and tract volume (TV) of the CFTs and CST were measured.

### **Statistical analysis**

Statistical analysis was performed using the SPSS software (version 25.0; IBM Corp., Armonk, NY, USA). The Shapiro–Wilk test was used for normality testing among the measurements. Independent t-tests (age) and chi-square tests (sex) were performed to analyze the general characteristics between patients and the control group, setting the level of significance at  $p < 0.05$ . One-way analysis of variance was used to determine differences in DTI parameters (FA and TV) of the CFTs and CST between the patient and control groups.

Post-hoc analysis was performed using Bonferroni correction with a level of significance of  $p < 0.017$ .

## Results

DTI analysis in the MCA patient group was performed in 28 of 35 patients. For some patients, CFTs from the secondary motor area (n=4) and CST from M1 (n=3) were not reconstructed because of severe brain injury and Wallerian degeneration. Fourteen of the 28 patients had a lesion in the right hemisphere, while 14 had a lesion located in the left hemisphere.

Table 1 shows the mean values of the DTI parameters of the CFTs from the secondary motor area and the CST in the patient (affected and unaffected hemispheres) and control groups. In the CFT from the dPMC, there were significant differences in the mean FA and TV values between the affected and unaffected hemispheres and the control group ( $P<0.05$ ). The post-hoc analysis revealed that the mean FA values of the affected hemisphere were significantly lower than those of the unaffected hemisphere and control group ( $P<0.05$ ). Additionally, the mean TV value of the affected hemisphere was significantly lower than that of the unaffected hemisphere ( $P<0.05$ ).

Regarding the CFT from the SMA, there were significant differences in the mean FA and TV values between the affected and unaffected hemispheres and the control group ( $P<0.05$ ). The post-hoc analysis revealed that the mean FA value of the affected hemisphere was significantly lower than that of the unaffected hemisphere and the control group ( $P<0.05$ ). Additionally, the mean TV values of the affected hemisphere were significantly lower than those of the unaffected hemisphere ( $P<0.05$ ).

The CST from M1 showed a significant difference in the mean FA and TV values between the affected and unaffected hemispheres and the control group ( $P<0.05$ ). The mean FA and TV values of the affected hemisphere were significantly lower than those of the unaffected hemisphere and control group in the post-hoc analysis ( $P<0.05$ ).

## Discussion

In the present study, we investigated injury of the CST from the secondary motor area and CST in patients with MCA territory infarction using DTT. In the affected hemisphere, the FA value of the CST and CFT from the dPMC and SMA were significantly lower than those of the unaffected hemisphere and the control group. The TV value of the CST and CFT from the dPMC and SMA were significantly lower in the affected hemisphere than in the unaffected hemisphere. Regarding the DTT parameters, the FA value represents the degree of directionality of water molecule diffusion and integrity of white matter microstructures such as axons, myelin, and microtubules; therefore, it reflects the fiber density, axonal diameter, and white matter myelination.<sup>21,32</sup> The TV value indicates the total number of neural fibers in the neural tract determined by the total number of voxels.<sup>32</sup> Consequently, decreases in the FA and TV values of the CST and CFTs from the secondary motor area indicated injury of the neural tracts following MCA territory infarction.

Our results confirmed that MCA territory infarction induces a decrease in fiber integrity and amounts of CST and CFT from the dPMC in the affected hemisphere. The MCA perfused various brain regions, including subcortical regions (e.g., corona radiata, internal capsule, globus pallidus, caudate nucleus, thalamus) and the cerebral cortex (e.g., primary motor cortex and premotor cortex).<sup>33-36</sup> According to fMRI studies, subcortical infarction in the corona radiata and internal capsule is confirmed following MCA territory infarction.<sup>37-39</sup> Given that the CST and CFT axons project to the corona radiata and internal capsule,<sup>34,35</sup> we thought that degeneration of the CST and CFT could be attributed to damage in the subcortical white matter by MCA territory infarction. However, our results showed no significant difference in the TV of the CFT from the dPMC between the affected and control groups. In the acute phase of cerebral infarction, extensive injury of the white matter occurs along with inflammation and edema around the periphery of the hematoma.<sup>40,41</sup> The CFT

from the secondary motor area in some patients with acute MCA was not reconstructed due to severe brain injury. Because we excluded data that could not be reconstructed, it is possible that there was no significant difference between the affected and control groups in the TV of the CFT from the secondary motor area.

It is generally known that the SMA is supplied with blood by the anterior cerebral artery.<sup>42,43</sup> However, our results indicated deformation of the CFT from the SMA in the affected hemisphere following MCA territory infarction. Considering the CFT fiber projected corona radiata, internal capsule, and cerebral peduncle, which supply blood flow to the branches of the MCA,<sup>16,18,25,44</sup> we believe that damage to the CFT from the SMA occurred at the subcortical level by the MCA infarction.

In conclusion, we demonstrated injury to the CFT from the dPMC and SMA in ischemic stroke patients following MCA territory infarction. The results of this study provide an understanding of the pathological mechanisms underlying motor weakness and limb kinetic apraxia in patients with MCA. Additionally, detecting injury to the CFT from the dPMC and SMA would benefit the prognosis and planning of intervention strategies for patients with MCA territory infarction. However, this study has several limitations. First, a relatively small number of patients were recruited. Second, the analysis of fiber tracking is operator-dependent and may underestimate the fibers of the neural tract owing to fiber complexity and the crossing fiber effect.<sup>45,46</sup> Therefore, further prospective studies should be conducted to address these limitations.

**Sources of Funding:** This research was supported by the National Research Foundation of Korea (NRF) grant funded by the Korea government (MSIP)(2021R1F1A1064353).

**Disclosures:** None

## References

1. Bath P, Bath F, Smithard D. Interventions for dysphagia in acute stroke. Cochrane library. Issue 2. 2000
2. Dimmick SJ, Faulder KC. Normal variants of the cerebral circulation at multidetector ct angiography. *Radiographics*. 2009;29:1027-1043
3. Gibo H, Carver CC, Rhoton AL, Lenkey C, Mitchell RJ. Microsurgical anatomy of the middle cerebral artery. *Journal of neurosurgery*. 1981;54:151-169
4. Pai SB, Varma R, Kulkarni R. Microsurgical anatomy of the middle cerebral artery. *Neurology India*. 2005;53:186
5. Bogousslavsky J, Caplan LR. *Stroke syndromes*. Cambridge University Press; 2001.
6. Jang SH, Chang MC. Motor outcomes of patients with a complete middle cerebral artery territory infarct. *Neural regeneration research*. 2013;8:1892
7. Chen I-H, Novak V, Manor B. Infarct hemisphere and noninfarcted brain volumes affect locomotor performance following stroke. *Neurology*. 2014;82:828-834
8. Kollen B, Van De Port I, Lindeman E, Twisk J, Kwakkel G. Predicting improvement in gait after stroke: A longitudinal prospective study. *Stroke*. 2005;36:2676-2680
9. Marsden J, Playford D, Day B. The vestibular control of balance after stroke. *Journal of Neurology, Neurosurgery & Psychiatry*. 2005;76:670-679
10. Do Lee H, Chang MC. Degeneration of the corticofugal tract from the secondary motor area in a parkinson's disease patient with limb-kinetic apraxia: A case report. *Medicine*. 2017;96
11. Jang SH, Chang CH, Do Lee H. Limb-kinetic apraxia due to injury of the corticofugal tract from the secondary motor area in a stroke patient. *American Journal of Physical Medicine & Rehabilitation*. 2016;95:e115-e116
12. Jang SH. Motor recovery mechanisms in patients with middle cerebral artery infarct:

- A mini-review. *European neurology*. 2012;68:234-239
13. Do KH, Yeo SS, Lee J, Jang SH. Injury of the corticoreticular pathway in patients with proximal weakness following cerebral infarct: Diffusion tensor tractography study. *Neuroscience letters*. 2013;546:21-25
  14. Lee HD, Jang SH. Injury of the corticoreticular pathway in patients with mild traumatic brain injury: A diffusion tensor tractography study. *Brain Injury*. 2015;29:1219-1222
  15. Rüber T, Schlaug G, Lindenberg R. Compensatory role of the cortico-rubro-spinal tract in motor recovery after stroke. *Neurology*. 2012;79:515-522
  16. Newton JM, Ward NS, Parker GJ, Deichmann R, Alexander DC, Friston KJ, et al. Non-invasive mapping of corticofugal fibres from multiple motor areas—relevance to stroke recovery. *Brain*. 2006;129:1844-1858
  17. Leiguarda RC, Marsden CD. Limb apraxias: Higher-order disorders of sensorimotor integration. *Brain*. 2000;123:860-879
  18. Jang SH, Seo JP. Limb-kinetic apraxia due to injury of corticofugal tracts from secondary motor area in patients with corona radiata infarct. *Acta Neurologica Belgica*. 2016;116:467-472
  19. Jang SH. The role of the corticospinal tract in motor recovery in patients with a stroke: A review. *NeuroRehabilitation*. 2009;24:285-290
  20. Jo HM, Choi BY, Chang CH, Kim SH, Lee J, Chang MC, et al. The clinical characteristics of motor function in chronic hemiparetic stroke patients with complete corticospinal tract injury. *NeuroRehabilitation*. 2012;31:207-213
  21. Mori S, Crain BJ, Chacko VP, Van Zijl PC. Three-dimensional tracking of axonal projections in the brain by magnetic resonance imaging. *Annals of Neurology: Official Journal of the American Neurological Association and the Child Neurology Society*.

- 1999;45:265-269
22. Kunitatsu A, Aoki S, Masutani Y, Abe O, Hayashi N, Mori H, et al. The optimal trackability threshold of fractional anisotropy for diffusion tensor tractography of the corticospinal tract. *Magnetic resonance in medical sciences*. 2004;3:11-17
  23. Lee HD, Seo JP. Mild bradykinesia due to an injury of corticofugal-tract from secondary motor area in a patient with traumatic brain injury. *The Journal of Korean Physical Therapy*. 2021;33:304-306
  24. Kim HJ, Kim SJ, Kim HS, Choi CG, Kim N, Han S, et al. Alterations of mean diffusivity in brain white matter and deep gray matter in parkinson's disease. *Neuroscience letters*. 2013;550:64-68
  25. Shelton FDN, Reding MJ. Effect of lesion location on upper limb motor recovery after stroke. *Stroke*. 2001;32:107-112
  26. Kim JS, Pope A. Somatotopically located motor fibers in corona radiata: Evidence from subcortical small infarcts. *Neurology*. 2005;64:1438-1440
  27. Jun Lee S, Son Kim M, Jang SH. White matter abnormalities in spontaneous subarachnoid hemorrhage: A tract-based spatial statistics study. *Stroke*. 2020;51:e246-e249
  28. Netter FH. Atlas of neuroanatomy and neurophysiology. 2010
  29. Mayka MA, Corcos DM, Leurgans SE, Vaillancourt DE. Three-dimensional locations and boundaries of motor and premotor cortices as defined by functional brain imaging: A meta-analysis. *Neuroimage*. 2006;31:1453-1474
  30. Seo J, Jang S. Different characteristics of the corticospinal tract according to the cerebral origin: Dti study. *American Journal of Neuroradiology*. 2013;34:1359-1363
  31. Jang SH. Somatotopic arrangement and location of the corticospinal tract in the brainstem of the human brain. *Yonsei medical journal*. 2011;52:553-557

32. Assaf Y, Pasternak O. Diffusion tensor imaging (dti)-based white matter mapping in brain research: A review. *Journal of molecular neuroscience*. 2008;34:51-61
33. Donzelli R, Marinkovic S, Brigante L, De Divitiis O, Nikodijevic I, Schonauer C, et al. Territories of the perforating (lenticulostriate) branches of the middle cerebral artery. *Surgical and Radiologic Anatomy*. 1999;20:393-398
34. Purves D, Augustine G, Fitzpatrick D, Katz L, LaMantia A, McNamara J, et al. Neuroscience 2nd edition. Sunderland (ma) sinauer associates. *Types of Eye Movements and Their Functions*. 2001
35. Miyai I, Suzuki T, Kang J, Kubota K, Volpe BT. Middle cerebral artery stroke that includes the premotor cortex reduces mobility outcome. *Stroke*. 1999;30:1380-1383
36. Thirugnanachandran T, Beare R, Mitchell M, Wong C, Vuong J, Singhal S, et al. Anterior cerebral artery stroke: Role of collateral systems on infarct topography. *Stroke*. 2021;52:2930-2938
37. Cho K, Kang D, Kwon S, Kim J. Location of single subcortical infarction due to middle cerebral artery atherosclerosis: Proximal versus distal arterial stenosis. *Journal of Neurology, Neurosurgery & Psychiatry*. 2009;80:48-52
38. Adams Jr HP, Damasio HC, Putman SF, Damasio A. Middle cerebral artery occlusion as a cause of isolated subcortical infarction. *Stroke*. 1983;14:948-952
39. Tamura A, Tahira Y, Nagashima H, Kirino T, Gotoh O, Hojo S, et al. Thalamic atrophy following cerebral infarction in the territory of the middle cerebral artery. *Stroke*. 1991;22:615-618
40. Zhou Y, Wang Y, Wang J, Stetler RA, Yang Q-W. Inflammation in intracerebral hemorrhage: From mechanisms to clinical translation. *Progress in neurobiology*. 2014;115:25-44
41. Hatakeyama T, Okauchi M, Hua Y, Keep RF, Xi G. Deferoxamine reduces neuronal

- death and hematoma lysis after intracerebral hemorrhage in aged rats. *Translational stroke research*. 2013;4:546-553
42. Brugger F, Galovic M, Weder BJ, Kägi G. Supplementary motor complex and disturbed motor control—a retrospective clinical and lesion analysis of patients after anterior cerebral artery stroke. *Frontiers in neurology*. 2015;6:209
43. Mathew P, Batchala PP, Eluvathingal Muttikkal TJ. Supplementary motor area stroke mimicking functional disorder. *Stroke*. 2018;49:e28-e30
44. Morecraft RJ, Herrick JL, Stilwell □ Morecraft KS, Louie JL, Schroeder CM, Ottenbacher JG, et al. Localization of arm representation in the corona radiata and internal capsule in the non □ human primate. *Brain*. 2002;125:176-198
45. Wedeen VJ, Wang R, Schmahmann JD, Benner T, Tseng W-YI, Dai G, et al. Diffusion spectrum magnetic resonance imaging (ds) tractography of crossing fibers. *Neuroimage*. 2008;41:1267-1277
46. Yamada K, Sakai K, Akazawa K, Yuen S, Nishimura T. Mr tractography: A review of its clinical applications. *Magnetic resonance in medical sciences*. 2009;8:165-174

**Table 1.** Comparisons of diffusion tensor image parameters of the CFTs from the secondary motor area and CST between patients and the control group

|                   | Affected hemisphere <sup>a</sup> | Unaffected hemisphere <sup>b</sup> | Control <sup>c</sup> | <i>P</i>            | Post-hoc |
|-------------------|----------------------------------|------------------------------------|----------------------|---------------------|----------|
| CFT from the dPMC |                                  |                                    |                      |                     |          |
| FA                | 0.32±0.04                        | 0.36±0.02                          | 0.36±0.04            | <0.001 <sup>*</sup> | a<b,c    |
| TV                | 4268.21<br>±2254.83              | 5628.54<br>±1770.34                | 4774.45<br>±1326.97  | 0.021 <sup>*</sup>  | a<b      |
| CFT from the SMA  |                                  |                                    |                      |                     |          |
| FA                | 0.36±0.04                        | 0.39±0.04                          | 0.40±0.05            | <0.001 <sup>*</sup> | a<b,c    |
| TV                | 1583.50<br>±1245.93              | 2823.61<br>±1469.11                | 1991.83<br>±823.65   | 0.006 <sup>*</sup>  | a<b      |
| CST               |                                  |                                    |                      |                     |          |
| FA                | 0.35±0.04                        | 0.38±0.03                          | 0.39±0.02            | <0.001 <sup>*</sup> | a<b,c    |
| TV                | 3118.79<br>±2184.20              | 4529.39<br>±2310.04                | 4425.15<br>±1706.35  | 0.005 <sup>*</sup>  | a<b,c    |

Mean±SD, <sup>\*</sup>*P*<0.05; CFT, corticofugal tract; dPMC, dorsal premotor cortex; SMA, supplementary motor area; CST, corticospinal tract; FA, fractional anisotropy; TV, tract volume.



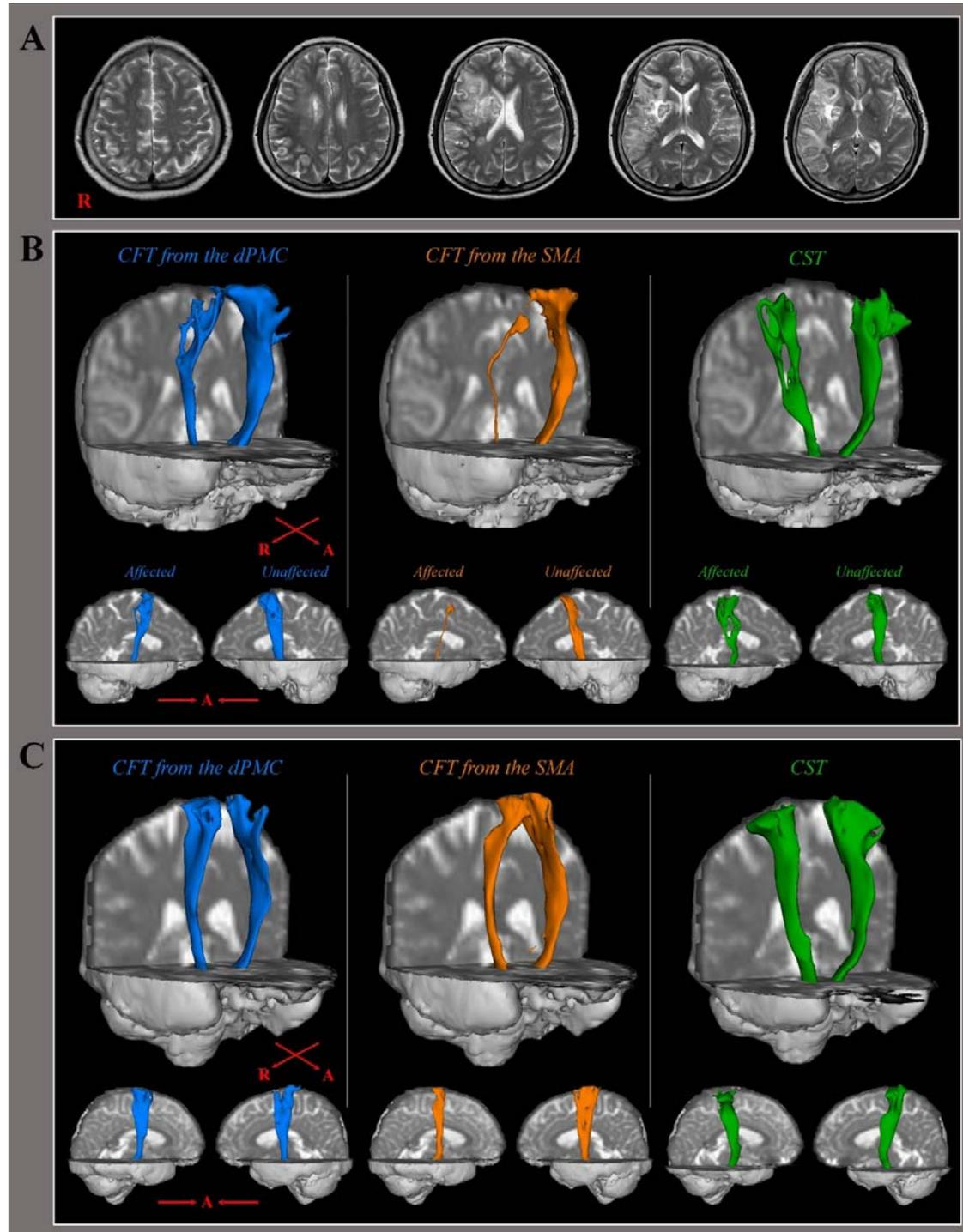

**Figure 1.** Diffusion tensor tractography (DTT) of the corticofugal tract (CFT) and corticospinal tract (CST) in middle cerebral artery (MCA) infarct patients and age-matched control subjects.

A: T2-weighted magnetic resonance images of a patient with right MCA infarct (50s female),  
B: DTT for the CFT from the dorsal premotor cortex (dPMC) (blue color) and supplementary motor area (SMA) (orange color) and the CST (green color), C: DTT for the CFT from the dPMC and SMA and the CST in a normal 40s female.

**A**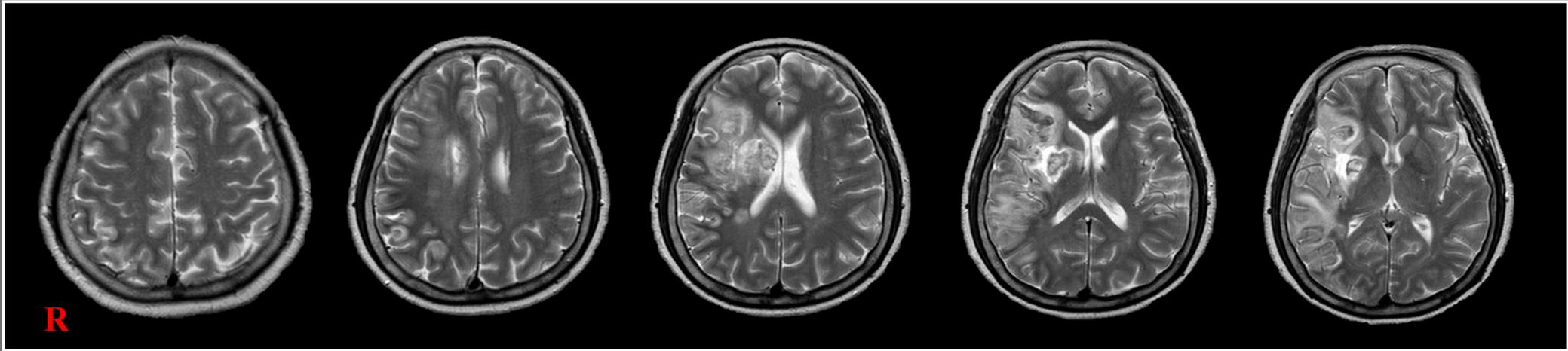 **B**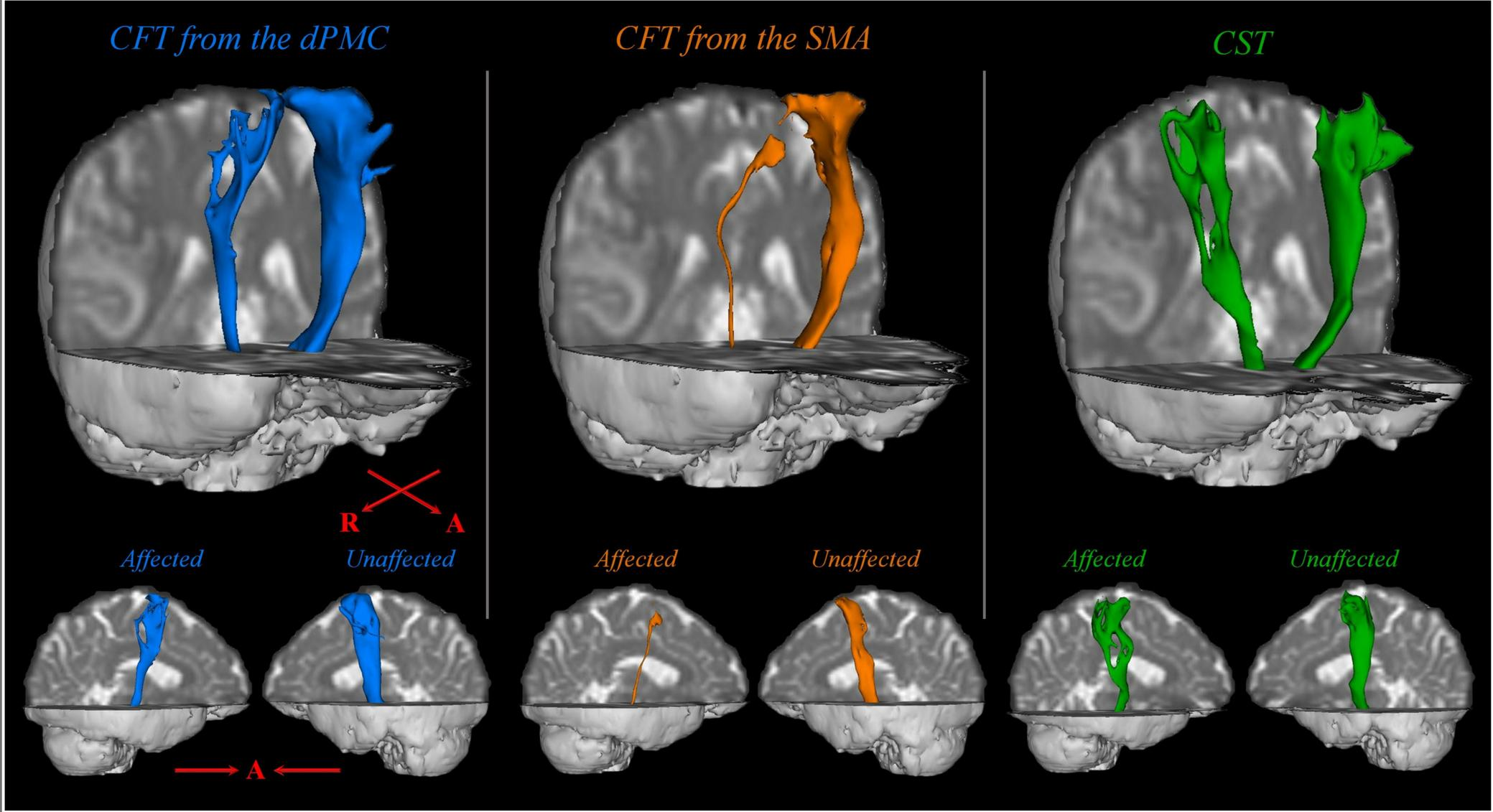 **C**

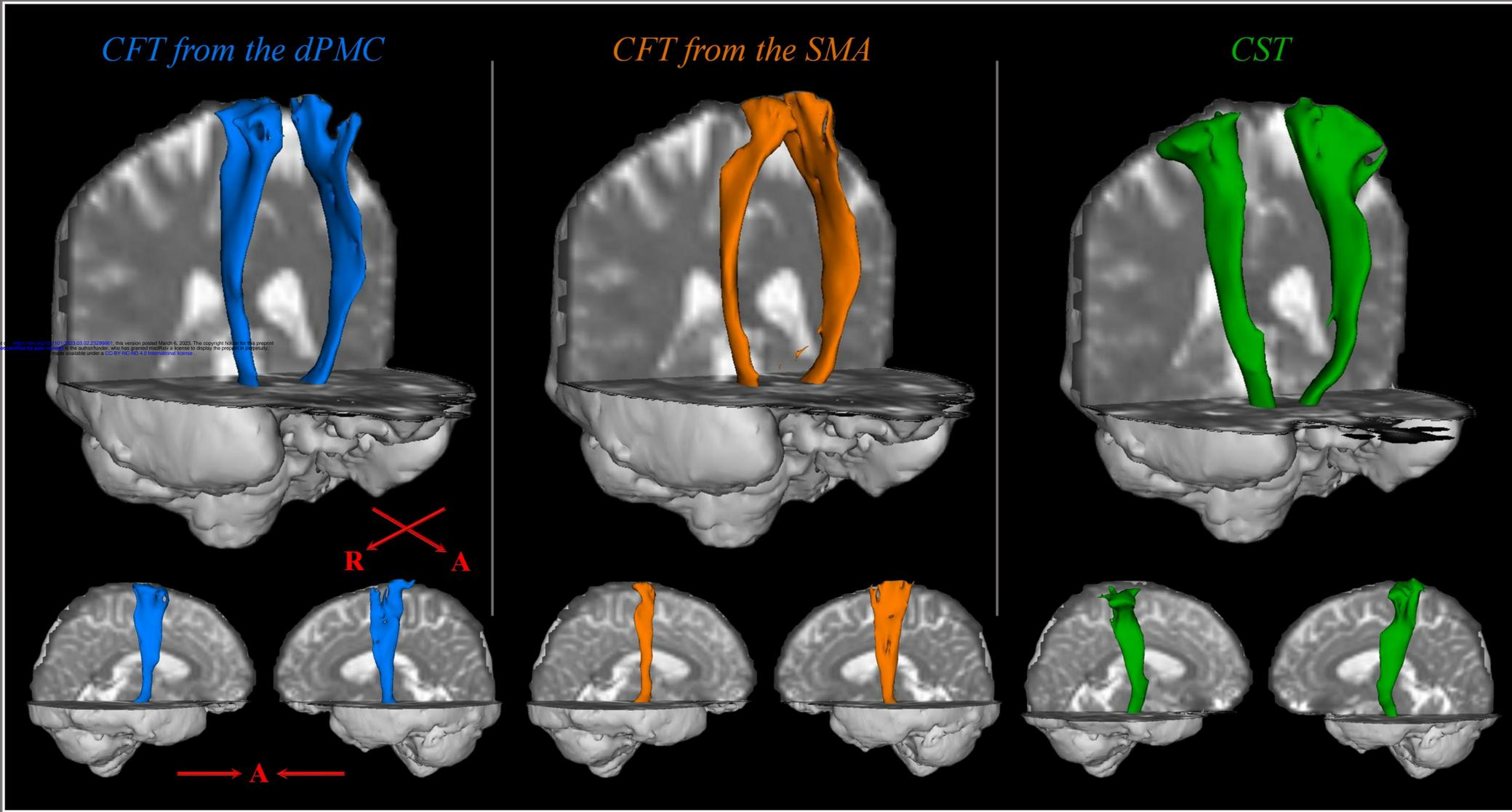

medRxiv preprint doi: <https://doi.org/10.1101/2023.03.06.23281111>; this version posted March 6, 2023. The copyright holder for this preprint (which was not certified by peer review) is the author/funder, who has granted medRxiv a license to display the preprint in perpetuity. It is made available under a CC-BY 4.0 International license.